



# Kutch

COMPUTRISED LAB

## Pathological Laboratory

Reg.No.F/459/jnd, L.M. No. W/Bhuj/304

*Paresh D. Khatri*

B.Sc. (Micro), M.L.T.  
(Medical Technologist)

Cell : +91 98253 72453

E-mail : kutchlab@yahoo.in

**Patient Name:** HARESH AHIR

**Age & Sex** : 34 Years Male

**Referred by** : DR. AMINABEN KHATRI.[BAMS]

**Date :** 25/02/2013

**Ref. No. :**14

25/02/2013 12:22:38 PM

### URINE ANALYSIS

Test	Result	Unit	Reference Interval
------	--------	------	--------------------

Sample : Random

#### PHYSICAL EXAMINATION

Quantity : 30 mL  
 Colour : Pale yellow  
 Appearance : Turbid  
 pH : 5.5  
 Specific Gravity : 1.030

#### CHEMICAL EXAMINATION

Protein (Albumin) : Trace  
 Sugar : NIL  
 Bile Salts & Pigments : NIL

#### MICROSCOPIC EXAMINATION / HPF

Pus Cells : 15-17 / hpf  
 Red Blood Cells : 8-10 / hpf  
 Epithelial Cells : 12-15 / hpf  
 Crystals : Ca. oxalates (+)  
 Amorphous material : NIL  
 Casts : NIL  
 Mucus threads : Few  
 Bacteria : PRESENT(FEW)

Lab : 103, 1st Floor, Sandeep Chamber, Opp. Hatkesh Complex, Chatthi Bari, Bhuj. Tel : 02832 225096

Res. : "Chitrakut", 36-A, Yogiraj Park, Opp. S. T. Workshop, Sanskar Nagar, Bhuj. Tel : 02832 227453

For, **Kutch Path. Lab.**

The test results are Subjected to variation due to technical limitations hence correlation with clinical findings & other investigations should be carried out





# Kutch

COMPUTRISED LAB

## Pathological Laboratory

Reg. No.F/459/Jnd.L.M. No.W/Bhuj/304

*Paresh D. Khatri*

**B.Sc. (Micro), M.L.T.**

(Medical Technologist)

Cell : +91 98253 72453

E-mail : kutchlab@yahoo.in

**Patient Name:** HARESHBHAI L.AHIR

**Age & Sex** : 34 Years Male

**Referred by** : DR. AMINABEN KHATRI.[BAMS]

**Date :** 23/03/2013

**Ref. No. :** 20

23/03/2013 07:23:41 PM

### URINE ANALYSIS

Test	Result	Unit	Reference Interval
------	--------	------	--------------------

Sample : Random

#### PHYSICAL EXAMINATION

Quantity : 15 mL  
Colour : Pale yellow  
Appearance : Clear  
pH : 6.0  
Specific Gravity : 1.015

#### CHEMICAL EXAMINATION

Protein (Albumin) : NIL  
Sugar : NIL  
Bile Salts & Pigments : NIL

#### MICROSCOPIC EXAMINATION / HPF

WBCs Cells : Occasional  
Red Blood Cells : NIL  
Epithelial Cells : 3-4 / hpf  
Crystals : NIL  
Amorphous material : NIL  
Casts : NIL  
Bacteria : NIL

Lab : 103, 1st Floor, Sandeep Chamber, Opp. Hatkesh Complex, Chattthi Bari, Bhuj, Tel : 02832 - 225096  
Res : "Chitrakut", 36-A, Yogiraj Park, Opp. S.T. Workshop, Sanskar Nagar, Bhuj, Tel : 02832 - 227453

The Test results are subjected to variation due to technical Limitations. Hence Correlation With clinical findings & other investigations should be carried out

  
Sign.





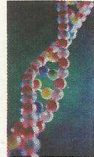

## NAVKAR COLOUR DOPPLER CENTRE

22, Vijaynagar, Opp. G.E.B., Near Golden Palace,  
Bhuj (Kachchh)-370 001. Ph.: (C) 252190, 224726

**DR. JIGAR C. SALVI**

M.D. D.M.R.E. (Radiology)  
Consultant Radiologist & Sonologist

**DR. ARCHANA J. SALVI**

M.D. D.M.R.E. (Radiology)  
Consultant Radiologist & Sonologist

**HARESHBHAI LAXMANBHAI**

REF. BY : -DR.NANDINI JOBANPUTRA M.D.

DATE : 13/02/2012

AGE : 32

SEX : M

### ABDOMINAL SONOGRAPHY (M)

**LIVER:** appears normal in size and echopattern.No focal lesion seen.No dilated IHBR seen.PV and CBD appear normal.

**SPLEEN:** appears normal in size and echopattern.No focal lesion seen.

**GALL BLADDER:** appears normal.No calculus or changes of cholecystitis or mass lesion seen.

**PANCREAS:** appears normal in size and echopattern.No focal mass lesion or changes of pancreatitis seen.

**BOTH KIDNEYS:** appear normal in size and echopattern.No evidence of calculus or hydronephrosis or mass lesion seen involving left kidney. There is 4 mm size calculus seen in lower calyx of right kidney.

RK: 9.83 X 3.41 cm. LK: 9.25 X 4.07 cm.

No ascites or lymphadenopathy is seen.No evidence of free fluid or mass lesion is seen in RIF.No evidence of abnormally dilated bowel loops or bowel wall thickening is seen.

**URINARY BLADDER:** appears normal.No calculus or mass lesion seen.

**PROSTATE:** appears normal in size and echopattern.

**COMMENT :** RIGHT RENAL CALCULUS.

**ADV:** Clinical co-relation and further investigation.

Thanks for ref.

DR.JIGAR SALVI.

DR.ARCHANA SALVI.



## NAVKAR COLOUR DOPPLER CENTRE

22, Vijaynagar, Opp. G.E.B., Near Golden Palace,  
Bhuj (Kachchh)-370 001. Ph.: (C) 252190, 224726

**DR. JIGAR C. SALVI**

M.D. D.M.R.E. (Radiology)  
Consultant Radiologist & Sonologist

**DR. ARCHANA J. SALVI**

M.D. D.M.R.E. (Radiology)  
Consultant Radiologist & Sonologist

**HARESHBHAI AHIR**

REF. BY : **DR.AMINA KHATRI BAMS**

DATE : **28/02/2013**

AGE : **34**

SEX : **M**

### ABDOMINAL SONOGRAPHY (M)

**LIVER:** appears normal in size and echopattern. No focal lesion seen. No dilated IHBR seen. PV and CBD appear normal.

**SPLEEN:** appears normal in size and echopattern. No focal lesion seen.

**GALL BLADDER:** appears normal. No calculus or changes of cholecystitis or mass lesion seen.

**PANCREAS:** appears normal in size and echopattern. No focal mass lesion or changes of pancreatitis seen.

**BOTH KIDNEYS:** appear normal in size and echopattern. No evidence of calculus or hydronephrosis or mass lesion seen involving either kidney.

RK: 10.48 X 5.33 cm. LK: 10.19 X 4.48 cm.

No ascites or lymphadenopathy is seen. No evidence of free fluid or mass lesion is seen in RIF. No evidence of abnormally dilated bowel loops or bowel wall thickening is seen.

**URINARY BLADDER:** appears normal. No calculus or mass lesion seen.

**PROSTATE:** appears normal in size and echopattern.

**COMMENT :** NORMAL SONOGRAPHIC APPEARANCE OF LIVER, SPLEEN, GALL BLADDER, PANCREAS, BOTH KIDNEYS, URINARY BLADDER AND PROSTATE.

**ADV:** Clinical co-relation and further investigation.

Thanks for ref.

DR. JIGAR SALVI.

DR. ARCHANA SALVI.

